

# Myocarditis and cardiomyopathy

Jonathan Buggey and Chantal A. ElAmm

#### **Purpose of review**

The aim of this study is to summarize the literature describing the pathogenesis, diagnosis and management of cardiomyopathy related to myocarditis.

#### **Recent findings**

Myocarditis has a variety of causes and a heterogeneous clinical presentation with potentially lifethreatening complications. About one-third of patients will develop a dilated cardiomyopathy and the pathogenesis is a multiphase, multicompartment process that involves immune activation, including innate immune system triggered proinflammatory cytokines and autoantibodies. In recent years, diagnosis has been aided by advancements in cardiac MRI, and in particular T1 and T2 mapping sequences. In certain clinical situations, endomyocardial biopsy (EMB) should be performed, with consideration of left ventricular sampling, for an accurate diagnosis that may aid treatment and prognostication.

#### Summary

Although overall myocarditis accounts for a minority of cardiomyopathy and heart failure presentations, the clinical presentation is variable and the pathophysiology of myocardial damage is unique. Cardiac MRI has significantly improved diagnostic abilities, but endomyocardial biopsy remains the gold standard. However, current treatment strategies are still focused on routine heart failure pharmacotherapies and supportive care or cardiac transplantation/mechanical support for those with end-stage heart failure.

#### **Keywords**

cardiac MRI, cardiomyopathy, endomyocardial biopsy, myocarditis

## INTRODUCTION

Myocarditis refers to inflammation of the myocardium and may be caused by infectious agents, systemic diseases, drugs and toxins, with viral infections remaining the most common cause in the developed countries [1]. The clinical symptoms associated with myocarditis are highly variable and may range from chest pain, palpitations and heart failure to cardiogenic shock and death [2<sup>•</sup>]. Myocarditis may progress to a dilated cardiomyopathy (DCM) in nearly 30% of cases, and accounts for 9–16% of all nonischemic DCM among adult patients [3]. This review will focus on the recommended criteria for diagnosis, understanding the pathophysiology, treatment options and clinical outcomes.

## **EPIDEMIOLOGY**

Myocarditis will result in heart failure in around 12– 17% of adults with a death rate of approximately 8.4 per 100000. There are regional and temporal variations in myocarditis with a noted increased mortality from 1980 to 1995 that then declined. Men are more often affected than women with the peaks in prevalence seen in children and young adults aged 20–30 years [1].

## CAUSE

Viral infections are the most common cause of myocarditis in Europe and the United States with a temporal variation in the most prevalent causative pathogens. From the 1950s through the 1990s, the most frequently identified virus was coxsackievirus [4]. In the late 1990s, adenovirus was the most commonly detected virus in endomyocardial biopsy (EMB)s, and more recently parvovirus B19 and Human Herpesvirus 6 are the most common viruses identified.

In areas of Asia, such as Japan, the hepatitis C virus is a common cause of myocarditis and DCM, while Central and South America literature describe

University Hospitals Cleveland Medical Center, Harrington Heart and Vascular Institute, Cleveland, Ohio, USA

Correspondence to Jonathan Buggey, MD, UH Cleveland Medical Center, 11100 Euclid Avenue, Cleveland, OH 44106, United States. Tel: +1 216 983 4989; e-mail: Jonathan.Buggey@UHhospitals.org

Curr Opin Cardiol 2018, 33:000-000 DOI:10.1097/HCO.000000000000514

0268-4705 Copyright  $\ensuremath{{\ensuremath{\mathbb C}}}$  2018 Wolters Kluwer Health, Inc. All rights reserved.

www.co-cardiology.com

# **KEY POINTS**

- Myocarditis has variable clinical presentations, but may have deadly consequences.
- The most common viral causes for myocarditis are likely parvovirus B19 and HHV6.
- Cardiac MRI with contemporary T1 and T2 imaging is a well tolerated, accurate and noninvasive method for diagnosing myocarditis.
- When clinically indicated, endomyocardial biopsies are generally well tolerated and may help with accurate diagnosis, cause and management in patients with myocarditis.

causes such as Chagas disease, caused by the protozoa *Trypanosoma cruzi* [1]. In Africa, HIV is commonly associated with myocarditis and DCM, although coinfections with other viruses may also exist [1] (Table 1).

# **PATHOPHYSIOLOGY**

The pathogenesis of myocarditis depends on the specific pathogen. However, much of our understanding into the pathogenesis and progression to an inflammatory DCM stems from animal models infected with coxsackievirus. The pathogenesis is believed to be a multiphase process that involves multiple compartments and begins with entry of the virus into myocardial cells via viral-specific receptors (coxsackiadenovirus receptor or CAR) [5,6] and subsequent direct inflammatory injury to the myocardium. This inflammation and damage to the cardiac muscle leads to the exposure of myosin that induces the body's first line of defense against the

Table 1. Causes of myocarditis	
Infectious	Noninfectious
Coxsackie virus	Giant cell myocarditis
Parvovirus-B19	Drug-induced hypersensitivity
Epstein–Barr virus	Sarcoidosis
Human herpes virus 6	Systemic lupus erythematosus
Adenovirus	Eosinophilic myocarditis
Streptococcus	Idiopathic
Borrelia burgdorferi	
Trypanosoma cruzi	
HIV	
Influenza	
Cytomegalovirus	
Hepatitis C	

virus, the innate immune system via Toll-like receptors (TLRs) [7] and subsequent release of proinflammatory cytokines. The second part of the immune system response is the activation of T and B-cells. The innate immune system will in turn result in the activation of the acquired immunity with the expansion of T and B-cells resulting in inflammation along with necrosis, fibrosis and remodelling that involves different cellular compartments: the bone marrow derived compartment, the endothelial compartment that regulates the access of bone marrow derived cells to the heart, the interstitial compartment and the cardiomyocyte compartment, which interacts with the local milieu to shape the inflammatory response [8,9<sup>•</sup>].

Contemporary data have provided further support for the role of B-cell mediated antiheart autoantibodies in the development of myocarditis via passive antibody transfer in mouse models and ensuing histopathologic examination [10]. Furthermore, when compared with healthy controls, patients with inflammatory DCM were found to have higher levels of T helper (Th) 17 cells [11<sup>•</sup>], an established mediator of myocarditis-associated cardiomyopathy in murine models [12]. The investigators provide evidence for a myosin-associated TLR-2 ligand mechanism that triggers Th17 cytokine formation, and potentially contributes to the development of DCM in myocarditis [11<sup>•</sup>].

The progression of acute myocarditis to an inflammatory DCM, which only occurs in a subset of patients, is characterized by myocyte hypertrophy, apopotosis and fibrosis [13]. It has been shown that proinflammatory cytokines such as tumour necrosis factor (TNF)  $\alpha$ , interleukin (IL) 1 $\beta$  and IL-6 are elevated in mice with myocarditis [14], and TNF $\alpha$  and IL1 $\beta$  will depress human myocyte function in vitro [15]. In support of this mechanism, adult patients with DCM in fact have elevated levels of myocardial IL1β expression with concomitant myocardial hypertrophy and fibrosis [16]. Murine models of viral myocarditis have also shown that activation of Th2 cells and the subsequent production of IL-33 are protective from the development of DCM [17], further suggesting that patients who progress to a DCM may have genetic susceptibilities that lead to variations in the immune system response to myocardial viral infections. Other investigators have found that the persistence of virus in the myocardium is an important predictor of myocardial dysfunction [18]. Using EMB in 172 patients, they found that the continued presence of at least one of four common cardiovirulent viruses was associated with worse left ventricular ejection fraction (LVEF), and in contrast eradication of the virus was associated with a nearly 8% increase in LVEF

2 www.co-cardiology.com

Volume 33 • Number 00 • Month 2018

# DIAGNOSIS

Due to the nonspecific symptoms associated with acute myocarditis, providers must maintain a high level of clinical suspicion to avoid a delay in diagnosis and treatment. Patients will often report a prodrome of fever, rash, myalgias, arthalgias, fatigue and respiratory or gastrointestinal symptoms [13]. In young adults, acute myocarditis typically presents as chest pain mimicking a myocardial infarction (MI) or pericarditis with or without elevated troponin levels [2"]. A retrospective analysis of more than 6000 patients less than 50 years old who presented with troponin elevations found that myocarditis accounted for 8% [19"]. However, when compared with a MI, myocarditis was significantly more common in patients with troponin elevations who were less than 40 years old [19<sup>•</sup>]. In a recent study of 670 patients with suspected myocarditis, 52% presented with acute chest pain syndromes, 30% with subacute dyspnea and/or left ventricular dysfunction, and 63% had abnormal troponin levels [20<sup>••</sup>]. A recent position statement from the European Society of Cardiology (ESC) suggests that in the absence of significant angiographic coronary artery disease (stenosis  $\geq$ 50%) or preexisting conditions that could explain the clinical scenario, patients who have at least one of five common clinical presentations and/or certain supportive diagnostic testing should be considered as having 'clinically suspected myocarditis' and thus warrant further evaluation (Fig. 1) [3].

Although ECG, cardiac biomarkers and echocardiography all remain part of the initial evaluation for a patient with suspected myocarditis, individually, they cannot make a diagnosis with absolute certainty, and all lack sensitivity [21]. Although limitations exist with the technical aspect of EMB (e.g. sampling error and low sensitivity) [22] and the utility of the previously established histopathological Dallas criteria have come into question [23], EMB is still supported by the American Heart Association (AHA), American College of Cardiology (ACC) and ESC in certain situations [24]. Also, the 'revised Dallas criteria' have been proposed that also incorporate technical procedural aspects, immunohistochemistry and viral genome analysis [3]. However, given that the overall complication rate is low with experienced operators, and EMB may yield

important diagnostic and prognostic information, clinicians should not purposefully avoid the procedure in the appropriate clinical scenario [9<sup>•</sup>,24]. The sensitivity of the EMB increases when immunoperoxidase stains are used to detect CD3-stained T lymphocytes and/or CD68-stained macrophages along with human leukocyte antigen class II antibodies and viral stains [25].

In recent years, cardiac magnetic resonance (CMR) has become a widely used modality in the diagnosis of myocarditis, which has accounted for nearly one-third of the indications in a multinational registry of more than 27 000 patients receiving CMR [26]. Previously, the Lake Louise Consensus Criteria were established to evaluate for myocardial oedema, hyperemia and late gadolinium enhancement (LGE), in making the diagnosis of acute myocarditis [21]. However, the recently published MyoRacer-Trial studied 129 patients with CMR and EMB, comparing T1 and T2 mapping as well as the Lake Louise Criteria (LLC) [27\*\*]. The investigators found both T1 and T2 mapping provided superior diagnostic accuracy compared with the LLC for acute ( $\leq$ 14 days) symptoms, while only T2 mapping provided acceptable diagnostic accuracy in patients with chronic (>14 days) symptoms [27<sup>••</sup>]. Several studies have shown that the sensitivity and specificity are highest in patients with suspected acute rather than chronic myocarditis [27<sup>••</sup>,28], and among those with acute myocarditis, CMR is more sensitive in patients with chest pain (i.e. 'infarct-like') presentations (80%) than cardiomyopathic (57%) and arrhythmic (40%) presentations [29]. Overall, although the diagnosis of myocarditis can usually be made using clinical diagnostic criteria in conjunction with CMR, the role of EMB may be used in patients with heart failure and/ or cardiomyopathy, when a diagnostic dilemma remains despite noninvasive testing, or the results of the biopsy are likely to change clinical management. Furthermore, when EMB is indicated, clinicians should consider utilizing a left ventricular biopsy seeing as myocarditis primarily involves the left ventricle (LV), the sensitivity is higher than right ventricle (RV) biopsy, and the complication rates are similarly low (0.33%) with experienced operators [30].

## **TREATMENT AND PROGNOSIS**

The treatment options and outcomes of patients with myocarditis depends on a number of factors, including the clinical presentation (i.e. fulminant, acute, chronic active or chronic persistent), patient comorbidities and cause. For instance, acute myocarditis generally resolves in nearly 50% of patients

0268-4705 Copyright  $\ensuremath{\mathbb{C}}$  2018 Wolters Kluwer Health, Inc. All rights reserved.

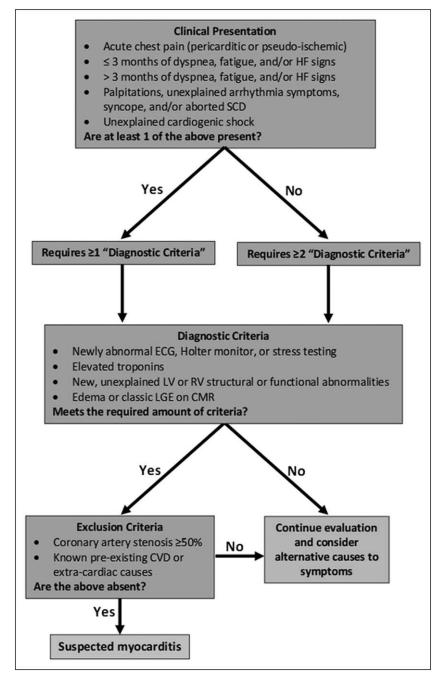

**FIGURE 1.** Proposed algorithm to diagnosis myocarditis. Patients who are asymptomatic require at least two diagnostic criteria to be present, while those who meet at least one of the typical clinical presentations require only one diagnostic criteria to be present. All patients require the exclusion of common disease states such as significant coronary artery disease, valvular heart disease, congenital heart disease and extracardiac diseases that may mimic myocarditis. CMR, cardiac magnetic resonance; CVD, cardiovascular disease; HF, heart failure; LGE, late gadolinium enhancement; LV, left ventricle; RV, right ventricle. Adapted from Caforio *et al.* [3].

in 2–4 weeks, nearly 30% of patients will develop DCM and the remaining nearly 20% of patients may deteriorate, require heart transplantation, or die [3]. In a retrospective analysis of patients with clinically suspected myocarditis undergoing EMB, New York Heart Association (NYHA) functional class III or IV,

immunohistological signs of inflammation, lack of beta-blocker therapy, lower ejection fraction [31] and QRS duration at least 120 ms were all associated with higher rates of cardiac death or heart transplantation [32]. Contemporary studies have utilized CMR to provide prognostic information [20<sup>••</sup>,33<sup>••</sup>].

#### 4 www.co-cardiology.com

Volume 33 • Number 00 • Month 2018

In a large cohort of more than 600 patients undergoing CMR for suspected myocarditis, LGE was strongly associated with higher rates of major adverse cardiovascular events (MACEs) during a median follow-up of 4.7 years [20\*\*]. Furthermore, the investigators found that patients with LVEF less than 40% had significantly higher annual MACE rates than those with LVEF at least 40%, and the presence of LGE was associated with incrementally higher annual MACE rates in either group. The association of LGE with MACE was strongest among patients with a septal distribution [20<sup>••</sup>]. Others have demonstrated that LGE in an anteroseptal distribution, compared with other distribution patterns, was associated with unfavorable outcomes, such as an increased risk of sudden cardiac death and heart failure hospitalization [33<sup>••</sup>].

For the subset of patients who develop heart failure and DCM, they should be treated with standard heart failure guideline-directed medical therapy (GDMT) [34]. Data on routine use of prednisone [35] or intravenous immune globulin (IVIG) [36] for idiopathic DCM have not shown significant benefit. However, a small pilot study of 17 patients with high viral loads of Parvovirus B19 and chronic DCM found IVIG administration improved LVEF and NYHA functional class [37], but this finding requires further investigation.

Patients with fulminant myocarditis present with rapid onset of symptoms and severe haemodynamic compromise requiring inotropic and/or mechanical circulatory support (MCS). Historically, patients with fulminant myocarditis, although more sick at presentation, were thought to have better long-term survival [38]. Large cohort data from Taiwan have supported the idea of similar long-term outcomes, but increased cardiovascular death in the first 3 months of diagnosis among fulminant myocarditis patients compared with those with nonfulminant presentations [39<sup>•</sup>]. Recent data have also supported the notion of worse early outcomes among fulminant myocarditis compared with acute nonfulminant myocarditis [40<sup>•</sup>]. In a retrospective analysis of 187 patients with acute myocarditis, 29% presented with fulminant myocarditis with an associated 18% in-hospital mortality rate and 25% composite of in-hospital mortality and heart transplant rates, compared with 0% for either endpoint among those with nonfulminant myocarditis [40<sup>•</sup>]. Notably, the overall improvement in LVEF during hospitalization was greater among patients with fulminant myocarditis, but the absolute LVEF at discharge remained less than those with nonfulminant myocarditis [40<sup>•</sup>].

Along with appropriate GDMT, when not contraindicated, patients with fulminant myocarditis require inotropic and/or temporary MCS, and may progress to requiring left ventricular assist device (LVAD) or heart transplant [40<sup>•</sup>]. One study found that 46% of patients requiring venoarterial extracorporeal membrane oxygenation (VA-ECMO) were able to be successfully decannulated and subsequently discharged from the hospital [41]. The absolute LVEF and change in LVEF were strong predictors of successful VA-ECMO [41]. Consistent with studies in other populations, temporary MCS is associated with higher rates of complications, particularly among ECMO patients, including renal failure, need for haemodialysis, stroke and ventricular arrhythmias [39<sup>•</sup>]. Although less than 1% of adults listed for heart transplantation in the United States have a diagnosis of myocarditis, the patients are typically younger, more often status 1A and more often required mechanical ventilation, biventricular mechanical support and ECMO [42"]. Although patients with a diagnosis of myocarditis were more likely to be delisted for clinical improvement, those who did receive a transplant had comparable outcomes to other heart transplant recipients [42<sup>•</sup>].

## CONCLUSION

Myocarditis is a disease with a variety of causes and nonspecific presentations that may range from mild symptoms to life-threatening cardiogenic shock and associated complications. Although EMB remains the gold standard for diagnosis, over the past several decades, the increased use of CMR has allowed for an accurate and noninvasive method to make the diagnosis of myocarditis. A minority of patients will develop a DCM, and the pathogenesis clearly involves an autoimmune process and subsequent sequale. The role of immunmodulators to improve cardiac function and clinical outcomes remains uncertain, and likely limited to specific subsets of patients. Continued investigation into the pathophysiology will allow for identification of potential therapeutic targets. Meanwhile, clinicians should be mindful that while most patients with acute myocarditis have resolution of symptoms, those who present with fulminant myocarditis have worse early outcomes and are at higher risks for treatment-related complications.

## Acknowledgements

None.

#### **Financial support and sponsorship** *None.*

## **Conflicts of interest**

The authors have no conflicts of interest to disclose.

0268-4705 Copyright  $\ensuremath{\mathbb{C}}$  2018 Wolters Kluwer Health, Inc. All rights reserved.

### REFERENCES AND RECOMMENDED READING

Papers of particular interest, published within the annual period of review, have been highlighted as:

- of special interest
- of outstanding interest
- Cooper LT Jr, Keren A, Sliwa K, et al. The global burden of myocarditis: part 1: a systematic literature review for the Global Burden of Diseases, Injuries, and Risk Factors 2010 study. Glob Heart 2014; 9:121–129.
- Bozkurt B, Colvin M, Cook J, et al. Current diagnostic and treatment strategies
  for specific dilated cardiomyopathies: a scientific statement from the Amer-

ican Heart Association. Circulation 2016; 134:e579-e646. This is a comprehensive position statement from the AHA and highlights up-to-date diagnostic and management strategies for myocarditis-associated inflammatory cardiomyopathy.

- Caforio AL, Pankuweit S, Arbustini E, et al. Current state of knowledge on aetiology, diagnosis, management, and therapy of myocarditis: a position statement of the European Society of Cardiology Working Group on Myocardial and Pericardial Diseases. Eur Heart J 2013; 34:2636-2648; 2648a-2648d.
- Schultheiss HP, Kuhl U, Cooper LT. The management of myocarditis. Eur Heart J 2011; 32:2616-2625.
- Bergelson JM, Cunningham JA, Droguett G, *et al.* Isolation of a common receptor for Coxsackie B viruses and adenoviruses 2 and 5. Science 1997; 275:1320-1323.
- Shi Y, Chen C, Lisewski U, et al. Cardiac deletion of the Coxsackievirusadenovirus receptor abolishes Coxsackievirus B3 infection and prevents myocarditis in vivo. J Am Coll Cardiol 2009; 53:1219–1226.
- Zhang P, Cox CJ, Alvarez KM, Cunningham MW. Cutting edge: cardiac myosin activates innate immune responses through TLRs. J Immunol 2009; 183:27–31.
- Frieler RA, Mortensen RM. Immune cell and other noncardiomyocyte regulation of cardiac hypertrophy and remodeling. Circulation 2015; 131:1019-1030.
- 9. Heymans S, Eriksson U, Lehtonen J, Cooper LT Jr. The quest for new approaches in myocarditis and inflammatory cardiomyopathy. J Am Coll

Cardiol 2016; 68:2348-2364. This is a comprehensive review of contempoary research into the diagnosis, pathophysiology and management of myocarditis.

- Caforio AL, Angelini A, Blank M, et al. Passive transfer of affinity-purified antiheart autoantibodies (AHA) from sera of patients with myocarditis induces experimental myocarditis in mice. Int J Cardiol 2015; 179:166–177.
- 11. Myers JM, Cooper LT, Kem DC, et al. Cardiac myosin-Th17 responses

promote heart failure in human myocarditis. JCI Insight 2016; 1:pii: e85851. This is a study that showed patients with inflammatory dilated cardiomopathy had higher levels of T helper (Th) 17 cells, which have been linked to the development of cardiomyopathy with myocarditis.

- Baldeviano GC, Barin JG, Talor MV, et al. Interleukin-17A is dispensable for myocarditis but essential for the progression to dilated cardiomyopathy. Circ Res 2010; 106:1646-1655.
- Elamm C, Fairweather D, Cooper LT. Pathogenesis and diagnosis of myocarditis. Heart 2012; 98:835–840.
- Gui J, Yue Y, Chen R, et al. A20 (TNFAIP3) alleviates CVB3-induced myocarditis via inhibiting NF-kappaB signaling. PLoS One 2012; 7:e46515.
- Cain BS, Meldrum DR, Dinarello CA, et al. Tumor necrosis factor-alpha and interleukin-1beta synergistically depress human myocardial function. Crit Care Med 1999; 27:1309–1318.
- 16. Patel MD, Mohan J, Schneider C, et al. Pediatric and adult dilated cardiomyo-

 pathy represent distinct pathological entities. JCI Insight 2017; 2:pii: 94382.
 This is a study that found elevated leves of myocardial IL1β expression with concomitant myocardial hypertrophy and fibrosis in adult patients with dilated cardiomyopathies.

- Abston ED, Coronado MJ, Bucek A, et al. Th2 regulation of viral myocarditis in mice: different roles for TLR3 versus TRIF in progression to chronic disease. Clin Dev Immunol 2012; 2012:129486.
- Kuhl U, Pauschinger M, Seeberg B, et al. Viral persistence in the myocardium is associated with progressive cardiac dysfunction. Circulation 2005; 112: 1965–1970.
- 19. Wu C, Singh A, Collins B, et al. Causes of troponin elevation and associated
  mortality in young patients. Am J Med 2018; 131:282–292.e1.

This study found that myocarditis was the most common cause of troponin elevations in patients less than 40 years old.

20. Grani C, Eichhorn C, Biere L, *et al.* Prognostic value of cardiac magnetic resonance tissue characterization in risk stratifying patients with suspected myocarditis. J Am Coll Cardiol 2017; 70:1964–1976.

This is a study using cardiac MRI in a large cohort of patients with suspect myocarditis that found patients with septal distribution of LGE had worse clinical outcomes.

- Friedrich MG, Sechtem U, Schulz-Menger J, et al. Cardiovascular magnetic resonance in myocarditis: a JACC White Paper. J Am Coll Cardiol 2009; 53:1475-1487.
- Chow LH, Radio SJ, Sears TD, McManus BM. Insensitivity of right ventricular endomyocardial biopsy in the diagnosis of myocarditis. J Am Coll Cardiol 1989; 14:915–920.
- Baughman KL. Diagnosis of myocarditis: death of Dallas criteria. Circulation 2006; 113:593-595.
- 24. Anderson L, Pennell D. The role of endomyocardial biopsy in the management of cardiovascular disease: a scientific statement from the American Heart Association, the American College of Cardiology, and the European Society of Cardiology. Eur Heart J 2008; 29:1696; author reply 1696-1697.
- 25. Leone O, Veinot JP, Angelini A, et al. 2011 consensus statement on endomyocardial biopsy from the Association for European Cardiovascular Pathology and the Society for Cardiovascular Pathology. Cardiovasc Pathol 2012; 21:245-274.
- Bruder O, Wagner A, Lombardi M, *et al.* European Cardiovascular Magnetic Resonance (EuroCMR) registry: multi national results from 57 centers in 15 countries. J Cardiovasc Magn Reson 2013; 15:9.
- 27. Lurz P, Luecke C, Eitel I, et al. Comprehensive cardiac magnetic resonance
  imaging in patients with suspected myocarditis: the MyoRacer-trial. J Am Coll Cardiol 2016: 67:1800-1811.

This study used cardiac MRI and found that T1 and T2 mapping, individually, were better at diagnosing myocarditis than the previously established LLC. Only T2 mapping was useful in patients with symptoms more than 14 days.

- Lurz P, Eitel I, Adam J, et al. Diagnostic performance of CMR imaging compared with EMB in patients with suspected myocarditis. JACC Cardiovasc Imaging 2012; 5:513–524.
- Francone M, Chimenti C, Galea N, *et al.* CMR sensitivity varies with clinical presentation and extent of cell necrosis in biopsy-proven acute myocarditis. JACC Cardiovasc Imaging 2014; 7:254–263.
- Cooper LT Jr. Role of left ventricular biopsy in the management of heart disease. Circulation 2013; 128:1492–1494.
- Kindermann I, Kindermann M, Kandolf R, et al. Predictors of outcome in patients with suspected myocarditis. Circulation 2008; 118:639-648.
- Ukena C, Mahfoud F, Kindermann I, et al. Prognostic electrocardiographic parameters in patients with suspected myocarditis. Eur J Heart Fail 2011; 13:398-405.
- **33.** Aquaro GD, Perfetti M, Camastra G, *et al.* Cardiac MR with late gadolinium enhancement in acute myocarditis with preserved systolic function: ITAMY
- study. J Am Coll Cardiol 2017; 70:1977-1987. This study showed that LGE in anteroseptal distribution was associated with
- higher rates of sudden cardiac death and heart failure hospitalization.
- 34. Yancy CW, Jessup M, Bozkurt B, et al. 2013 ACCF/AHA guideline for the management of heart failure: executive summary: a report of the American College of Cardiology Foundation/American Heart Association Task Force on practice guidelines. Circulation 2013; 128:1810–1852.
- Parrillo JE, Cunnion RE, Epstein SE, *et al.* A prospective, randomized, controlled trial of prednisone for dilated cardiomyopathy. N Engl J Med 1989; 321:1061–1068.
- McNamara DM, Holubkov R, Starling RC, et al. Controlled trial of intravenous immune globulin in recent-onset dilated cardiomyopathy. Circulation 2001; 103:2254–2259.
- Dennert R, Velthuis S, Schalla S, et al. Intravenous immunoglobulin therapy for patients with idiopathic cardiomyopathy and endomyocardial biopsy-proven high PVB19 viral load. Antivir Ther 2010; 15:193–201.
- McCarthy RE 3rd, Boehmer JP, Hruban RH, et al. Long-term outcome of fulminant myocarditis as compared with acute (nonfulminant) myocarditis. N Engl J Med 2000; 342:690–695.
- 39. Chang JJ, Lin MS, Chen TH, et al. Heart failure and mortality of adult survivors from acute myocarditis requiring intensive care treatment: a nationwide cohort study. Int J Med Sci 2017; 14:1241-1250.

This study found similar long-term outcomes but increased cardiovascular death within the first 3 months of diagnosis among fulminant myocarditis patients compared with those with nonfulminant.

40. Ammirati E, Cipriani M, Lilliu M, et al. Survival and left ventricular function
 changes in fulminant versus nonfulminant acute myocarditis. Circulation 2017; 136:529-545.

This study found worse early outcomes in patients with fulminant myocarditis, but patients did have greater relative recovery in left ventricular ejection fractions.

- 41. Sawamura A, Okumura T, Hirakawa A, et al. Early prediction model for successful bridge to recovery in patients with fulminant myocarditis supported with percutaneous venoarterial extracorporeal membrane oxygenationinsights from the CHANGE PUMP study. Circ J 2018; 82:699–707.
- 42. ElAmm CA, Al-Kindi SG, Oliveira GH. Characteristics and outcomes of patients with myocarditis listed for heart transplantation. Circ Heart Fail 2016; 9:pii: e003259.

This study found that a small portion of patients listed for transplant are due to myocarditis, but those who are listed are typically not only more critically ill but also more likely to be delisted for clinical improvement.

6 www.co-cardiology.com

Volume 33 • Number 00 • Month 2018